

FIG. 1

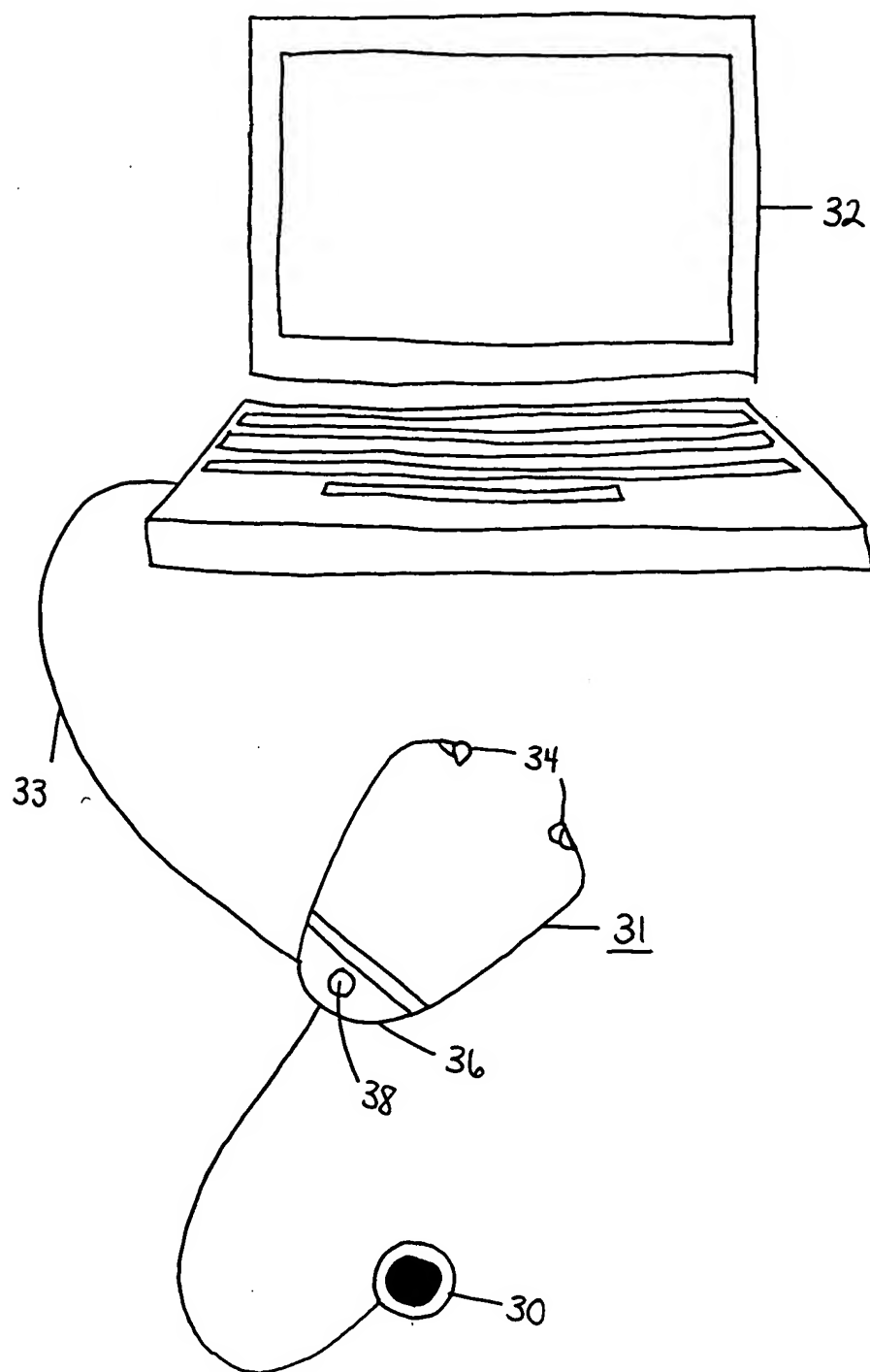

FIG. 2

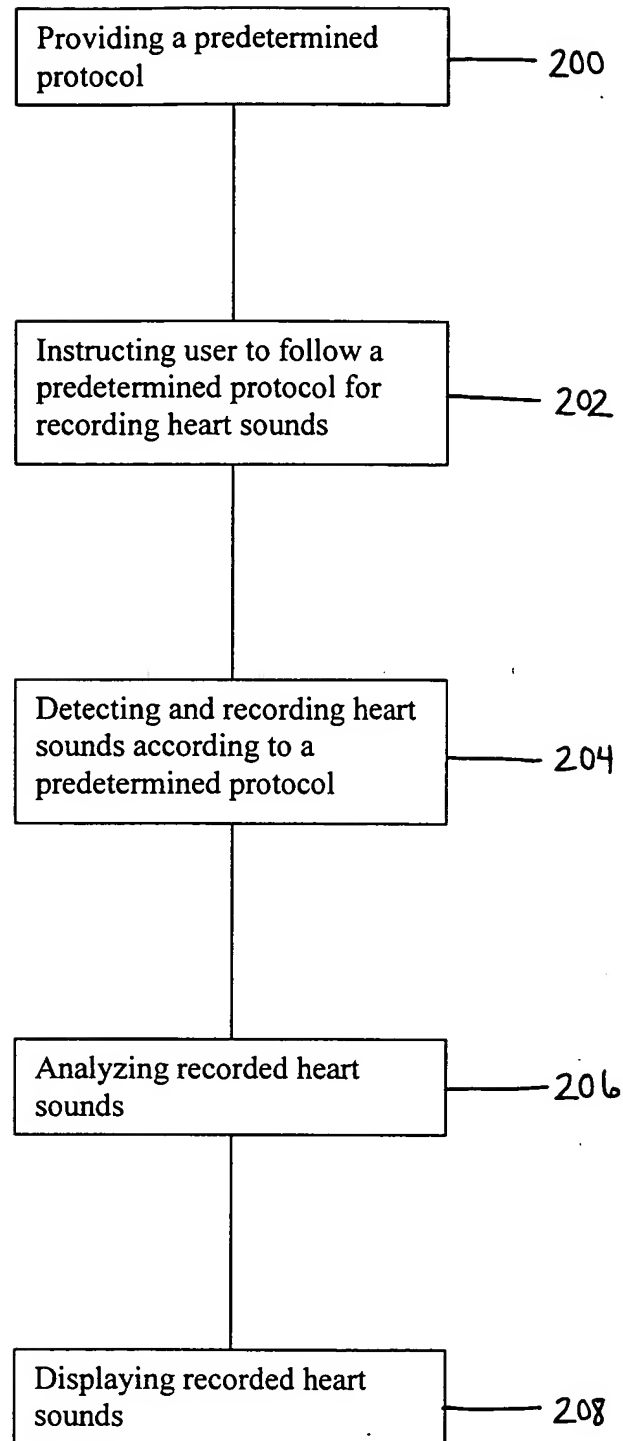

Figure 3

300

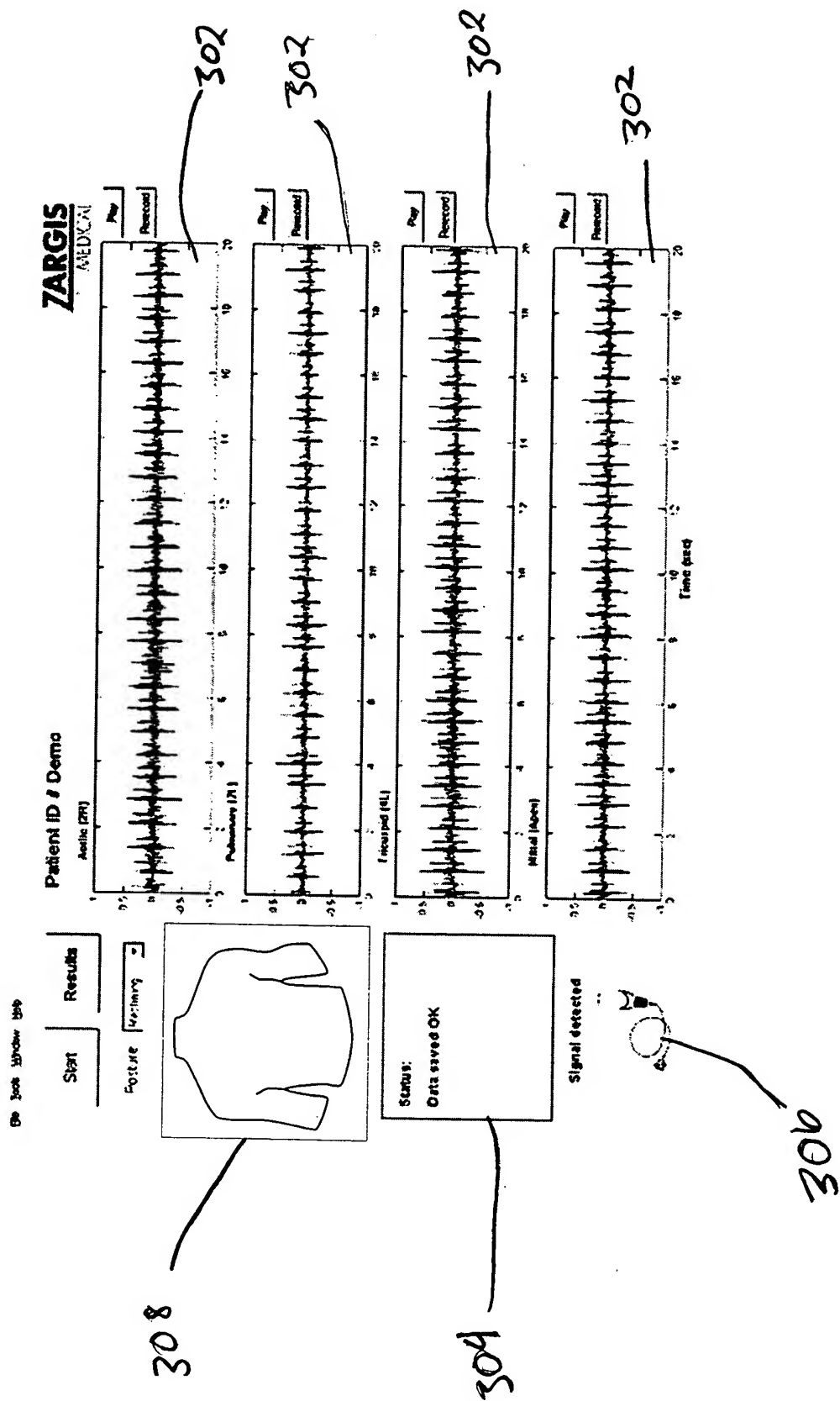

Figure 4

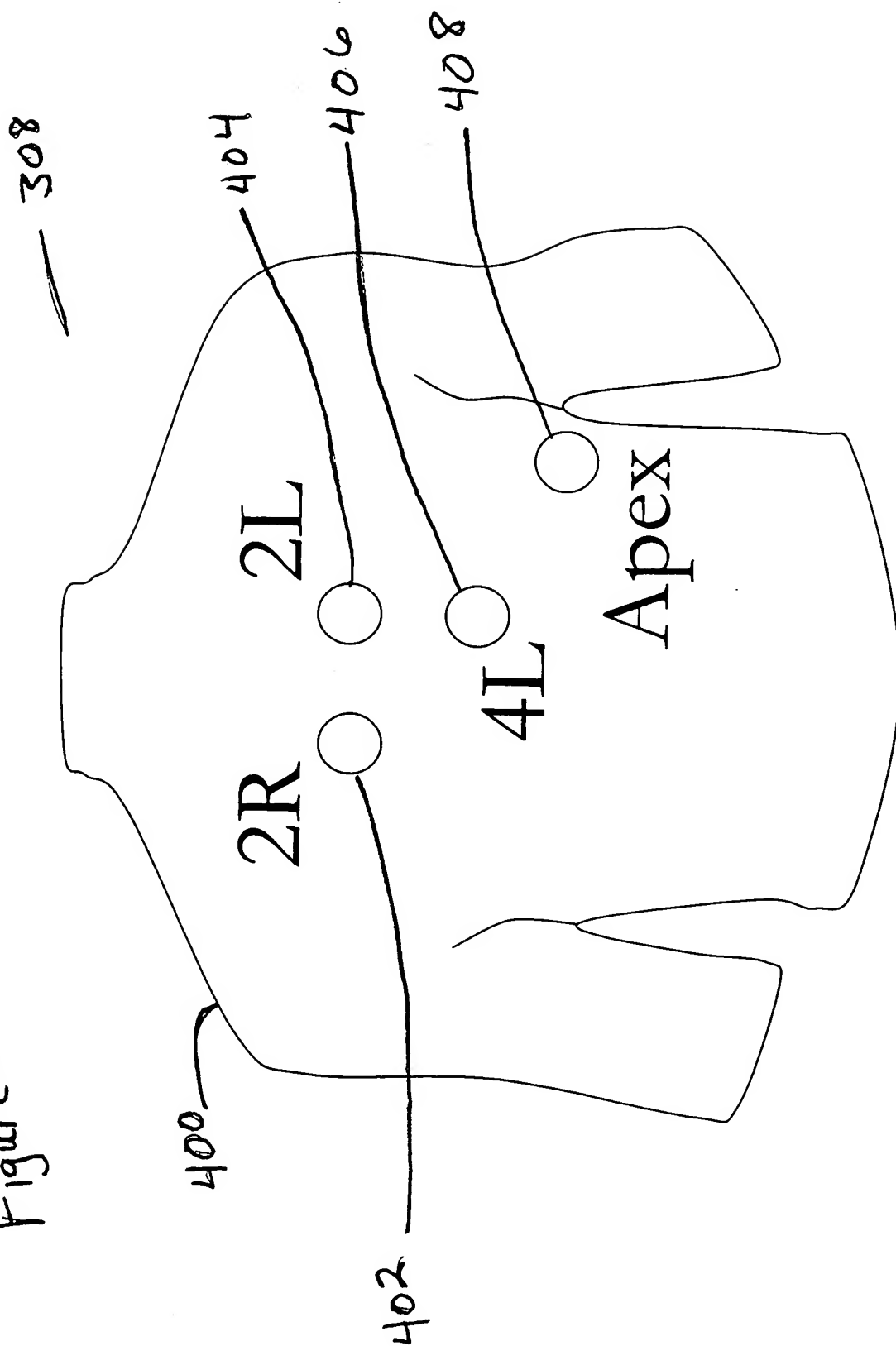

Figure 5A

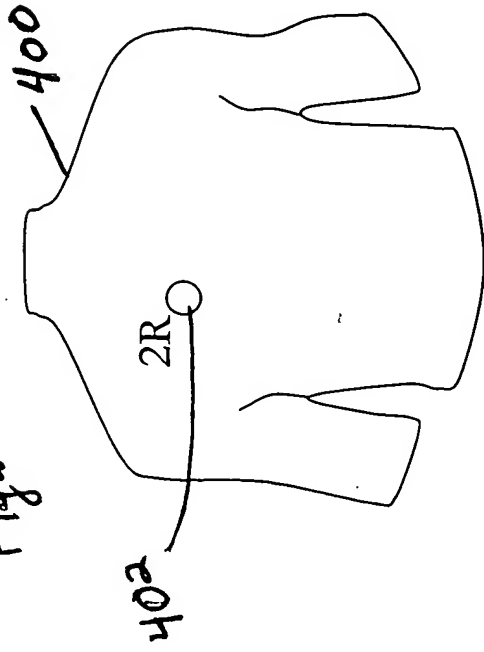

Figure 5B

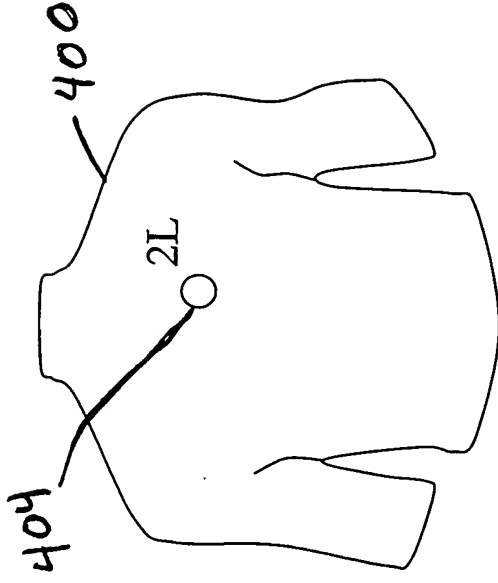

Figure 5C

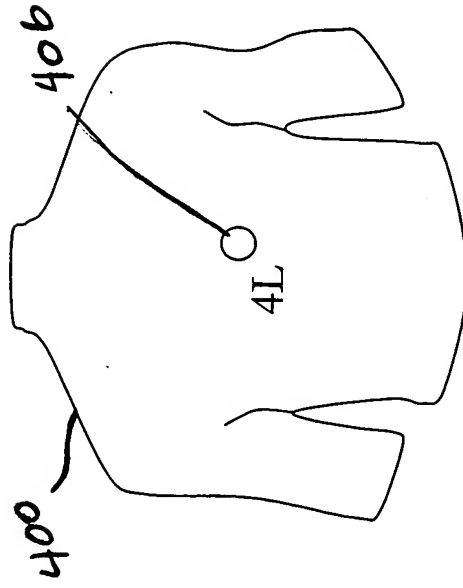

Figure 5D

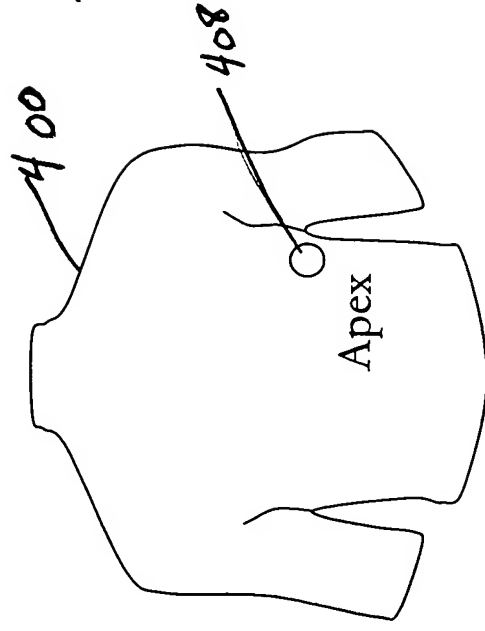

Figure 6

File Window Help

Print Report Close

Patient Name:
Recorded: 18-Jul-2003 14:18:41
Posture: Rectal
Hemodynamic parameters
Heart Rate: 58 ± 6 beats/min
RR interval: 1038 ± 100 ms
Systolic interval: 357 ± 36 ms
Diastolic interval: 681 ± 111 ms
Summary findings
2R: murmurs were detected in 76% of analyzed beats
2L: murmurs were detected in 75% of analyzed beats
4L: murmurs were detected in 78% of analyzed beats
Apex: murmurs were detected in 78% of analyzed beats
Comments

ZARGIS MEDICAL

Patient ID #: imdemo

Aortic (2R)



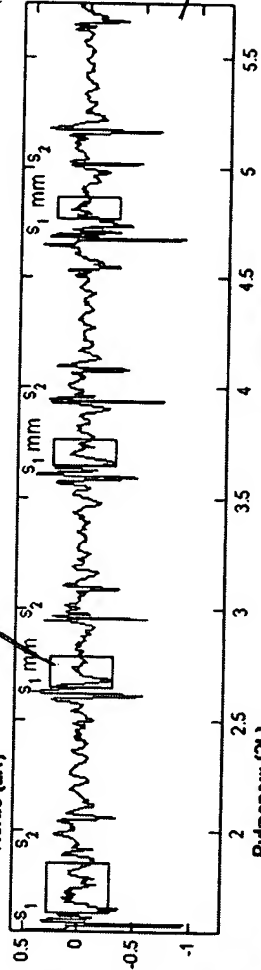

Pulmonary (2L)



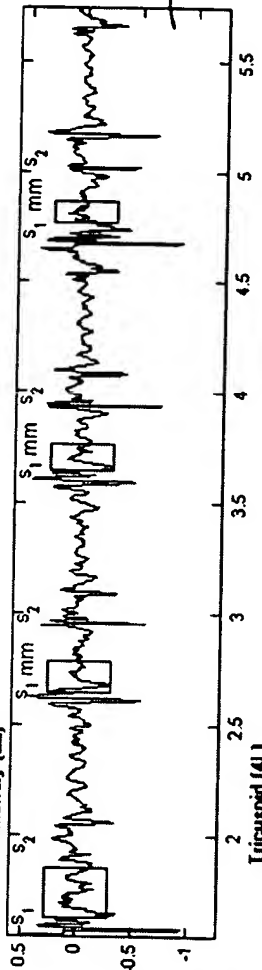

Tricuspid (4L)



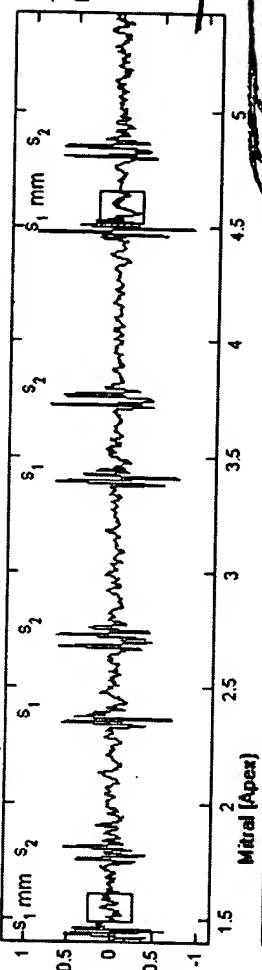

Mitral (Apex)



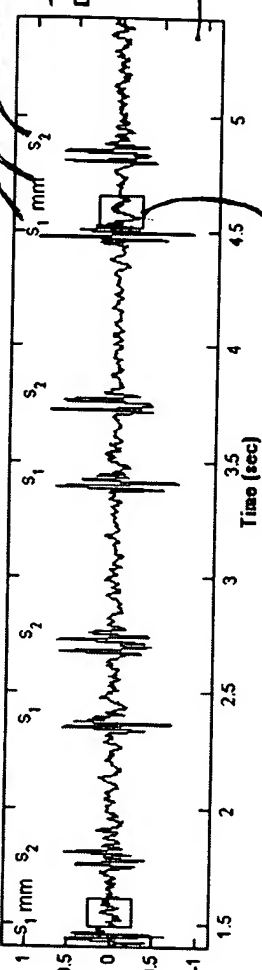

604